

L.METGE

F, 39 ans

Douleur thoracique









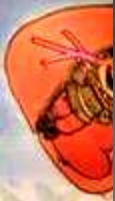

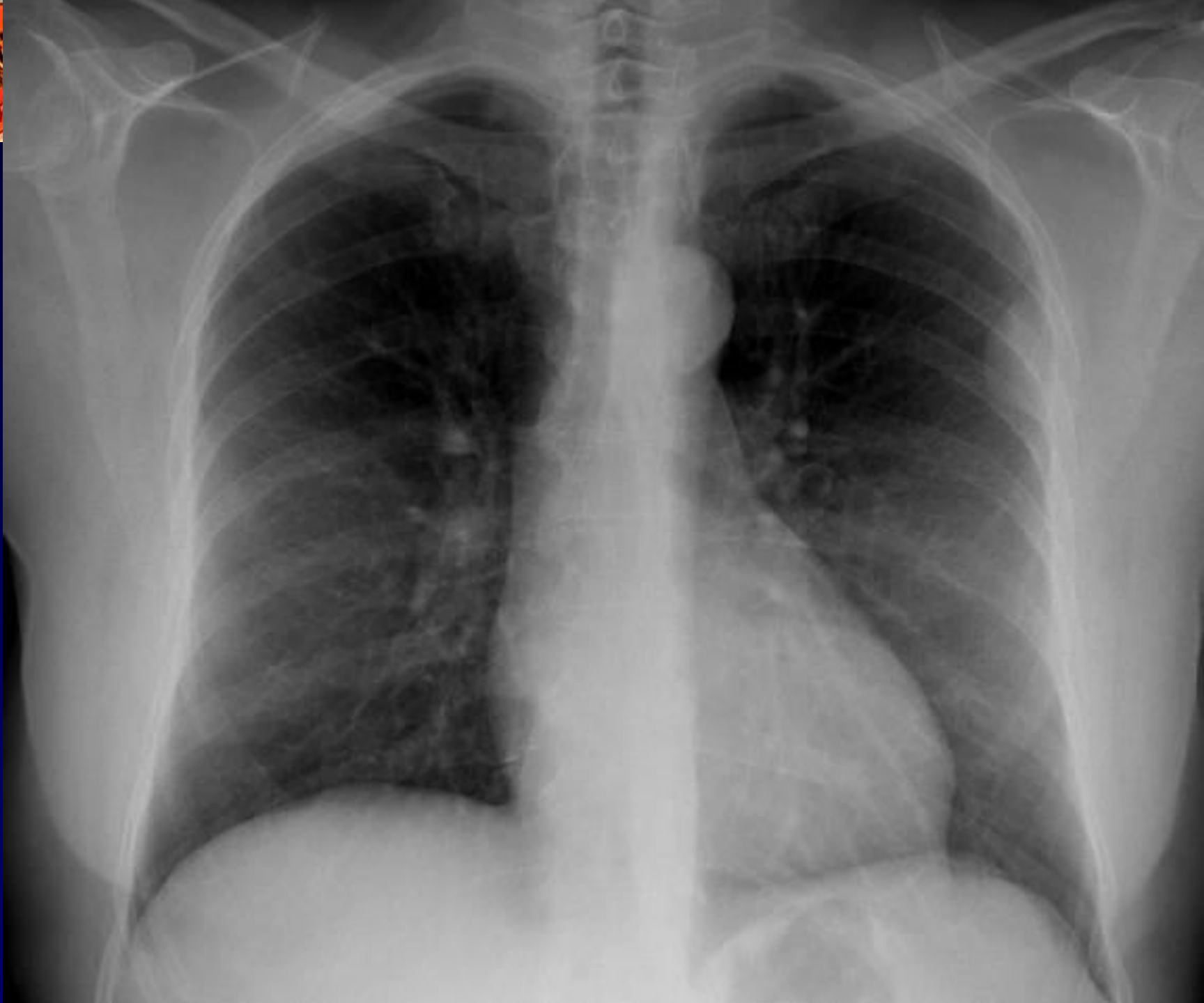

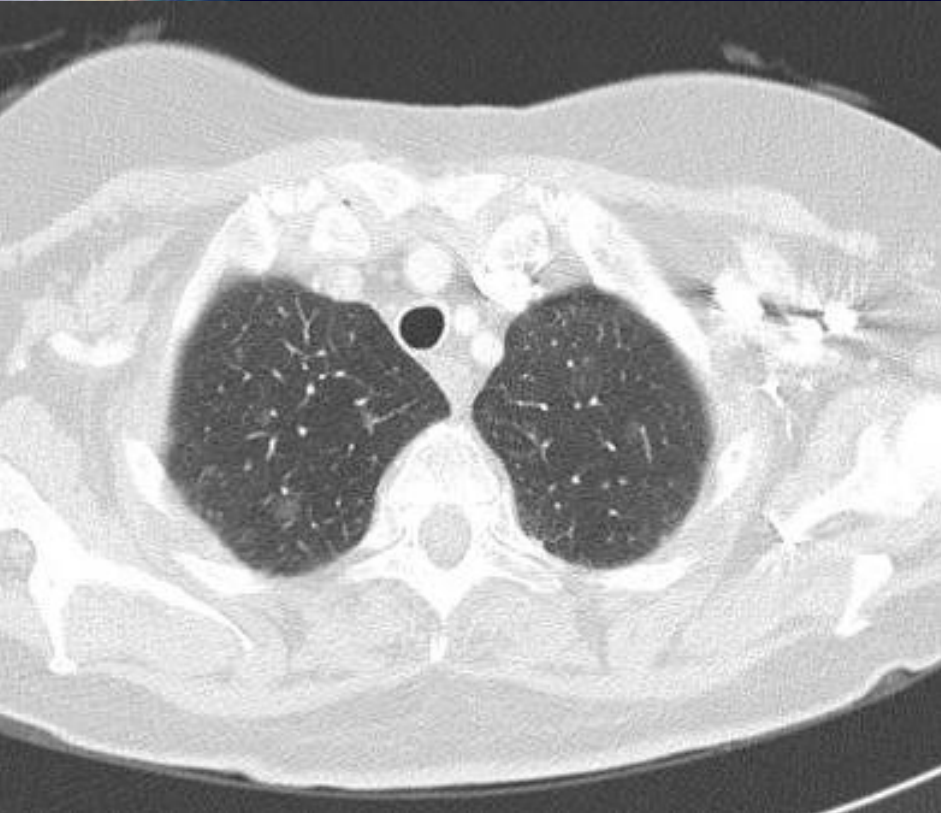

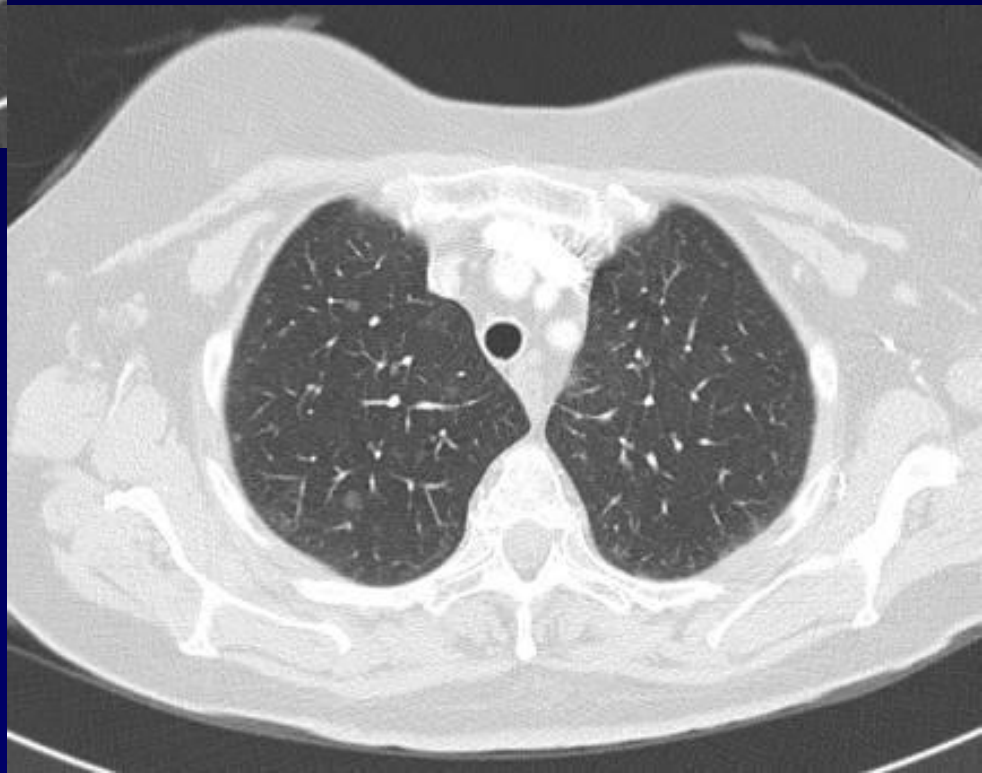

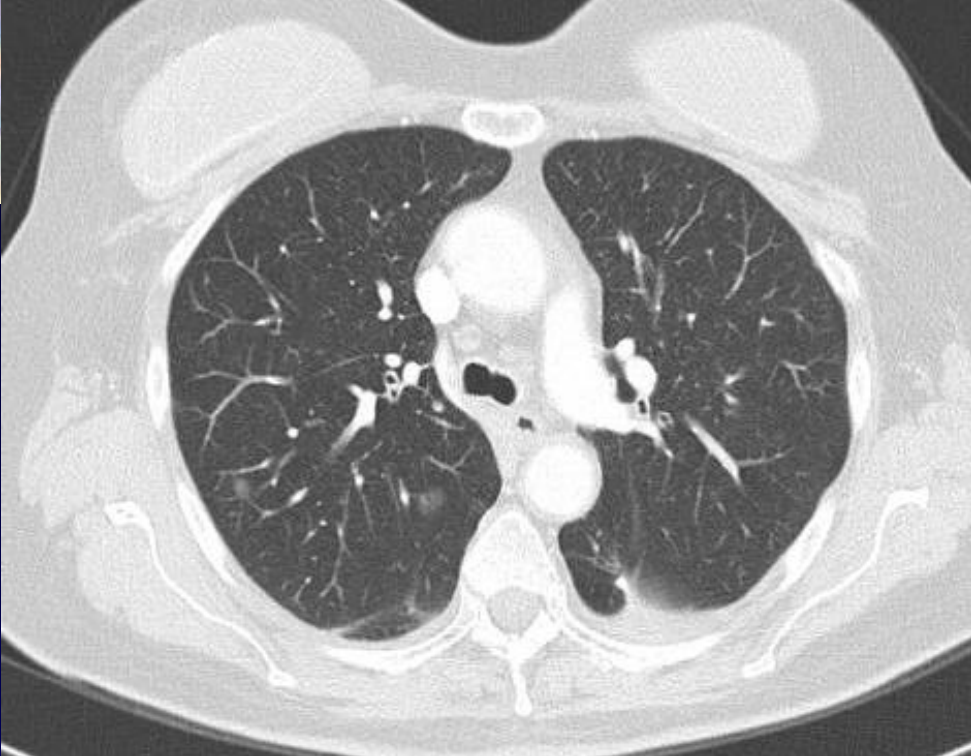

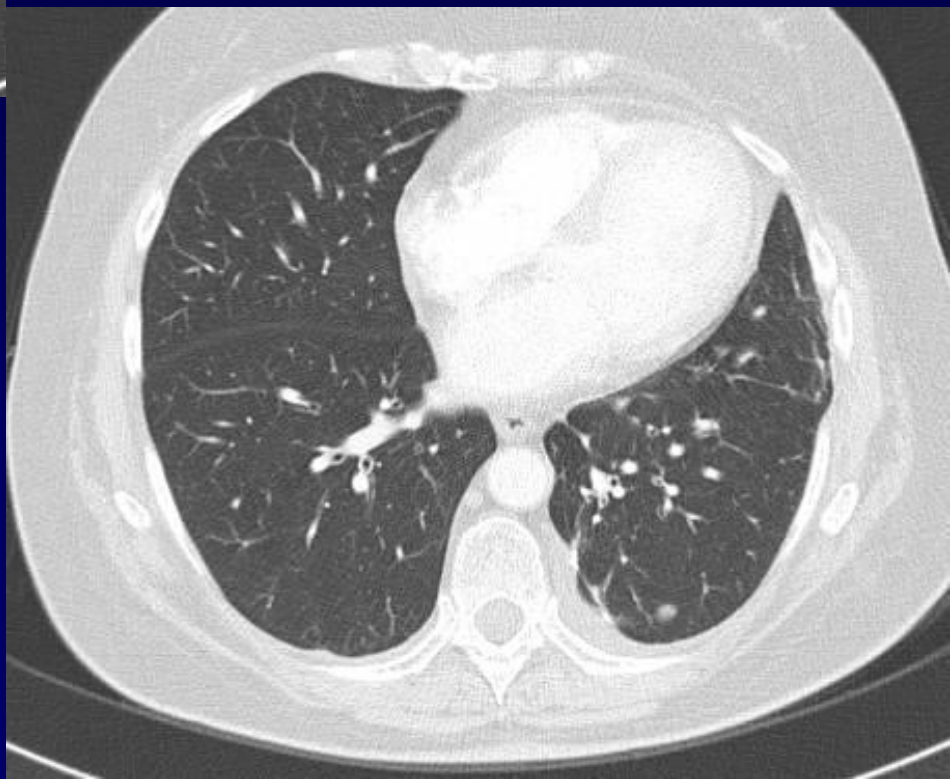

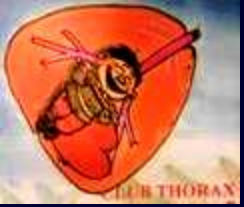

Diagnostic ?



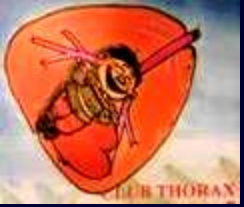

Diagnostic

Nodules d'aspect variable
Carcinome broncho alvéolaire
EGFR et KRAS -



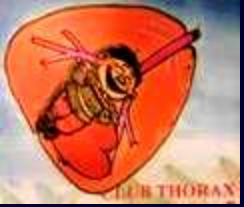

Evolution-Discussion-Point fort

Stabilité sous Tarceva®